The relation between pain duration and cortical thickness in patients with cervicogenic headache.

Sissel B. Roland ^{1, 3}, Per Aslaksen ^{2,3}, Gunnvald Kvarstein ^{2,3} 1) Finnmarkssykehuset 2) UiT The Arctic University of Norway 3) Universitetssykehuset i Nord Norge

FINNMÁRKKU BUOHCCIVIESSU



Lášmmodahttinguovddáš Opptreningssenteret

• UNIVERSITETSSYKEHUSET NORD-NORGE DAVVI-NORGGA UNIVERSITEHTABUOHCCEVIESSU



Background and aims

Cervicogenic headache (CEH) is defined as a secondary headache and is frequent among patients subjected to a cervikal trauma (1). Nociceptive and proprioceptive signals, conveyed by cervical afferent nerves, are considered to interfere with the lower trigeminal (2), vestibular and optokinetic system (3) connecting sensorimotor cortical areas including S1. In temporomandibular and other neck pain states increased cortical thickness is found in S1 and prefrontal cortex (4) and left precuneus (5). We aimed to explore potential cerebral changes in patients with chronic CEH compared with healthy controls.

Methods

Clinical features and structural MRI measures from 24 patients (Clinical Trial: NCT02908984) with a probable diagnosis of CEH according to the Antonaci's criteria (2) were compared with 24 gender and age-matched controls (HC). MRI scans were performed in a Siemens 3Tesla MRI and morphological analyses of cortical thickness and cerebral volumes were carried out with FreeSurfer (FS) version 6.0.

Results

We found no significant differences between CEH patients and HCs in cerebral volumes. However, there was a significant association between duration of the headache condition and cortical thickness of both hemispheres (6), including the areas anterior and posterior to the central sulcus, corresponding to the sensorimotor area (M1/S1), parietal lobe, right cingulate cortex, and left temporal lobe.

Conclusions

The areas with increased cortical thickness are involved in pain modulation and sensorimotor regulation and could reflect an adaptive mechanism to increased nociceptive and proprioceptive stimuli, as suggested for other longstanding, intermittent pain conditions (7).

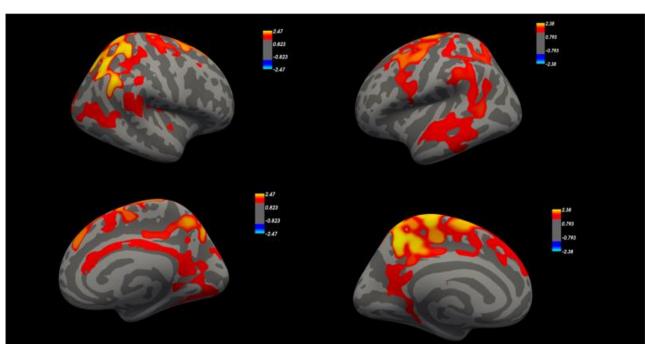

The statistical analyses of cortical thickness were performed by Permutation Analyses of Linear models (PALM), and the preprocessing of the cortical surfaces in the mris_preproc module in FreeSurfer 6.0. The analyses were controlled for the effects of age and sex. The significance level was P < .05 with correction for family-wise error rate. Colors on the figures and the bars denote the –log10 p-value and all images had thresholds at p < .05 FWER. The images were annotated using the Desikan-Killiany atlas in FS 6.0.

Inclusion criteria

Exclusion criteria

| Baseline characteristics | CEH patients N: 24 mean (SD)(range) | Healthy controls N: 27 mean (SD)(range) |
|--|---|---|
| Unilateral headache left side | 16 | - |
| Unilateral headache right side | 8 | - |
| Years since onset of headache | 15 (9)(2-35) | - |
| Number of positive Antonaci's criteria | 5,4 (0,6)(5-7) | - |
| Associated migraine (max 1 attach/month) (<i>number (%</i>) | 7 (29) | - |
| Days with headache/month | 1 <i>5,</i> 7 (7,3)(7- 31) | 0,1 (0,4)(0-2) |
| Days with neck pain/month | 20,5 (7,9)(7- 31) | 0 (0)(0) |
| Maximum headache intensity | 7,0 (1,8)(4-10) | 0,1 (0,6)(0-3) |
| Maximum neck pain intensity | 6,1(1,4)(4-8) | 0,0 (0,0)(0) |

Funding sources: Northern Norway Regional Health Authority and Finnmarkssykehuset Trust

| Minimum 2 year of longstanding neck pain and unilateral headache. | No other headache, but tension type headache or migraine max one time per month. No prophylactic medication for migraine. | |
|---|--|--|
| Minimum one headache attack per week, pain intensity (NRS) of ≥ 4 (scale 0-10) and minimum 30 min duration. | Conditions interfering with the interpretation of the MRI- scans like hypertension, hypercholesterolemia, diabetes mellitus, heart disease, vascular conditions, epilepsy, and drug demanding dysmenorrhea. | |
| Neck Disability Index score > 16 (0- 100). | No other pain condition, either local nor generalized. | |
| A likely cervicogenic headache; 5 out of Antonaci's 7 criteria. | Hopkins Symptom Checklist - 25 subscore for depressive symptoms < 2.2 | |
| Age 25-60 years | Contraindications to MRI, pregnancy and lactation. | |
| MRI of the neck during the last 2 years without any sign of pathology listed in the exclusion criteria | A malignant/progressive, systemic and neurodegenerative disease, syringomyelia, radiculopathy, as well as ongoing infection in the cervical spine and previous ischemic stroke. | |
| Understanding Norwegian language. | A past or present substance abuse or mental illness and in need for either medical or cognitive treatment. | |
| | Ongoing insurance claim. | |

References

1) Lord SM, Barnsley L, Wallis BJ, Bogduk N. Third occipital nerve headache: a prevalence study. J Neurol Neurosurg Psychiatry. 1994;57(10):1187-90

2) Bogduk N, Govind J. Cervicogenic headache: an assessment of the evidence on clinical diagnosis, invasive tests, and treatment. Lancet Neurol. 2009;8(10):959-68

3) Jull G SM, Falla D, Treleaven J, O'Leary S. Whiplash, Headache and Neck pain. Churchill Licingstone: Elsivier; 2008

4) Moayedi M, Weissman-Fogel I, Crawley AP, Goldberg MB, Freeman BV, Tenenbaum HC, et al. Contribution of chronic pain and neuroticism to abnormal forebrain gray matter in patients with temporomandibular disorder. Neuroimage. 2011;55(1):277-86

5) Woodworth DC, Holly LT, Mayer EA, Salamon N, Ellingson BM. Thickness and Subcortical Volume are Associated With Neurological Symptoms and Neck Pain in Patients With Cervical Spondylosis. Neurosurgery. 2019;84(3):588-98

6) Desikan RS, Segonne F, Fischl B, Quinn BT, Dickerson BC, Blacker D, et al. An automated labeling system for subdividing the human cerebral cortex on MRI scans into gyral based regions of interest. Neuroimage. 2006;31(3):968-80

7) Schmidth-Wilcke T, May A. Anatomical Reorganization of the Brain with Chronic Pain. In: Apkarian AV, editor The Brain Adapting with Pain. IASP and Wolters Kluwer; 2015. p. 245-54.

Copyright © 2019 Sissel B. Roland, sisselro@gmail.com