

SIMULTANEOUS ASSESSMENT OF PLAQUE MORPHOLOGY, MICRO-EMBOLIC SIGNAL STATUS AND PLATELET BIOMARKERS ENHANCES UNDERSTANDING OF THE PATHOGENESIS OF SYMPTOMS IN SYMPTOMATIC AND ASYMPTOMATIC CAROTID STENOSIS PATIENTS





Murphy SJX PhD MRCPI 2,5, Kinsella JA PhD FRCPI 6, Lim ST MRCPI 2,5, Dooley C 3, Kelly J 3, Tierney S FRCSI 3, Egan B FRCSI 3, Murphy SM MD, FRCPI 2,5, Walsh RA MD, MRCPI², Collins DR MD^{4,5}, Coughlan T MRCP^{4,5}, O'Neill D MD, FRCPI^{4,5}, Harbison J FRCPI⁷, Madhavan P FRCS(Ed)⁸, O'Neill SM MCh, FRCSI⁸, Colgan MP MD8, Meaney JF FRCR (UK) 9, Moran N PhD 10, Hamilton G MD, FRCS 11, McCabe DJH PhD, FRCPI, FESO, FAHA 1,2,5,12,13,14

Vascular Neurology Research Foundation ¹, Department of Neurology ², Department of Vascular Surgery ³, Age-Related Health Care Department ⁴ and Stroke Service ⁵, The Adelaide and Meath Hospital, Dublin, incorporating the National Children's Hospital (AMNCH) / Tallaght University Hospital, Ireland; Department of Neurology 6, St Vincent's University College Dublin, Ireland; Departments of Medicine for the Elderly/Stroke Service 7, Vascular Surgery 8, and Centre for Advanced Medical Imaging, Department of Radiology 9, St James Hospital / Trinity College Dublin, Ireland; Department of Molecular and Cellular Therapeutics 10, Royal College of Surgeons in Ireland, Dublin, Ireland; Department of Vascular Surgery 11, University Department of Surgery, Royal Free Hampstead NHS Trust, London, UK; Department of Clinical Neurosciences 12, Royal Free Campus, UCL Institute of Neurology, London, U.K; Irish Centre for Vascular Biology 13, Dublin, Ireland; Academic Unit of Neurology 14, School of Medicine, Trinity College Dublin, Ireland

Introduction

Relationship between plaque morphology, cerebral microembolic signals (MES) and platelet biomarkers in carotid stenosis remains unclear

Aims

- 1. ? Differences in Plaque Morphology on Colour Doppler Ultrasound (CDUS) in Recently Symptomatic vs. Asymptomatic 50-99% Carotid Stenosis patients
- 2. ? Plaque echodensity on CDUS influences markers of Platelet production / Activation or Turnover

Methods

- Data combined from 2 prospective, longitudinal observational, analytical studies (PACS & HEIST)
- Assessed Plaque morphology, **MES** Platelet data and Biomarkers in:
- -Recently Symptomatic 50-99% Carotid Stenosis (≤4/52 after TIA / Ischaemic Stroke (N = 42)VS.
- Asymptomatic 50-99% Carotid Stenosis Patients (N = 36)
- Plaque morphology on Doppler ultrasound graded with Gray-Scale Median (GSM) scoring [Fig. 1]:
- Echolucent plaques = GSM ≤ 25
- Echodense Plaques = GSM > 25
- 1-hour bilateral simultaneous Transcranial Doppler Ultrasound (TCD) of MCAs to classify MES status: MES+ve or MES-ve [Fig. 2]
- FBC analysis: Plt count + MPV
- Whole Blood Flow Cytometry: % Platelet CD62P & CD63 expression, % Leucocyte-Platelet Complexes and Reticulated Platelets

Results

Table 1: GSM & MES in Recently Symptomatic vs. Asymptomatic Patients: Medians [25th - 75th percentiles] or %s (absolute values)

Characteristic	Recently symptomatic (N = 42)	Asymptomatic (N=36)	P Value
GSM whole cohort	25 [13 – 36]	30 [14 – 43]	0.31
GSM moderate stenosis	18 [13 – 49.5]	37.5 [17.5 – 57.8]	0.27
GSM severe stenosis	29 [13 – 35]	22 [10.5 – 40.75]	0.797
GSM ≤ 25 (Echolucent)	21 (50%)	15 (41.66%)	0.50
Ipsilateral MES % (N)	16.7% (7)	0% (0)	0.013
GSM MES +VE	36 [19 – 58]	N/A	N/A
GSM MES -VE	25 [13 – 35.5]	30 [14 – 43]	0.39

Fig. 1: GSM scoring of plaques on B Mode images from CDUS

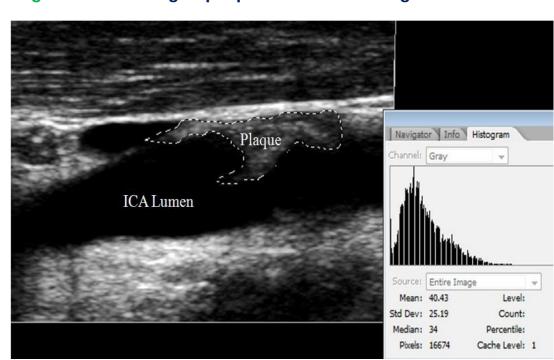

Fig. 2: TCD tracing: HITS = Micro-embolus in the MCA (Arrow)

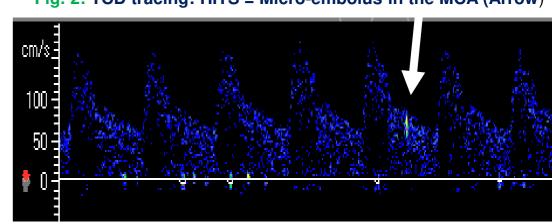

Table 2: Comparison of Platelet Biomarkers between patients with Echolucent (GSM ≤ 25) & Echodense (GSM > 25) plaques within groups and between Symptomatic vs. Asymptomatic GSM subgroups: Values are Medians [25th-75th percentiles]

Biomark	er	Recently Symptomatic GSM ≤ 25 (N = 21)	Recently Symptomatic GSM > 25 (N = 21)	P	Asymptomatic GSM ≤ 25 (N = 15)	Asymptomatic GSM > 25 (N = 21)	P	Recently Symptomatic vs. Asymptomatic GSM ≤ 25 P	Recently Symptomatic vs. Asymptomatic GSM > 25 P
Platelet Co		201 [187 – 259]	228 [195 – 277]	0.39	184 [146 – 214]	191 [163 – 224]	0.66	0.06	0.02
Mean Platelet (Citrate;		9.9 [9.25 – 10.4]	10 [9.2 – 10.5]	0.92	9.8 [9.2 – 10.8]	9.6 [9.3 – 9.8]	0.32	0.69	0.32
% CD62	P	1.92 [1.48 – 2.83]	2.2 [1.16 – 2.2]	0.85	2.12 [0.87 – 2.94]	2.18 [1.28 – 3.09]	0.35	0.44	0.87
% CD6	3	11.3 [7.86 – 15.3]	9.12 [5.15 – 15]	0.40	9.35 [6.89 – 11.9]	10.5 [6.8 – 15.15]	0.66	0.29	0.61
% Neutrop		2.53 [2.23 – 3.64]	3.3 [2.74 – 4.43]	0.04	2.75 [2.3 – 3.11]	2.7 [2.3 – 3.35]	0.95	0.63	0.032
% Monoc		5.2 [4.02 – 6.92]	6.3 [4.9 – 7.8]	0.23	4.85 [4.05 – 5.5]	4.55 [3.8 – 5.4]	0.69	0.45	0.02
% Lympho Platelet Com		2.58 [2.12 – 2.93]	2.91 [2.72 – 3.32]	0.014	2.36 [1.75 – 2.65]	2.53 [1.89 – 2.71]	0.80	0.26	0.001
Reticulat platelets		11.9 [8.1 – 22.4]	15.1 [8.9 – 19.5]	0.90	13.9 [7.2 – 25.8]	13.9 [9.2 – 20.6]	0.78	0.90	0.80

Discussion

- Consistent with prior data, MES more common in Recently Symptomatic vs. Asymptomatic moderate-severe carotid stenosis [Table 1]
- No differences in plaque echolucency between:
 - Symptomatic vs. Asymptomatic patients or
 - Recently Symptomatic MES+ve vs. MES-ve patients
- Recently Symptomatic patients with 'GSM-echodense plaques' had enhanced platelet production/secretion (higher platelet counts) and platelet activation (leuocyte-platelet complexes) vs. Asymptomatic GSM-echodense patients [Table 2]
- Simultaneous assessment with neurovascular-imaging & platelet biomarkers enhances our understanding of the pathogenesis of symptoms and may aid risk-stratification and clinical decision making in carotid stenosis patients

Acknowledgements:

Meath Foundation, Ireland; Irish Institute of Clinical Neuroscience (IICN) / Novartis Ireland Fellowship; Joint IICN / Merck Serono Fellowship in Neuroscience: Trinity College Dublin Innovation Bursary; Irish Heart Foundation Stroke Prevention Bursary Vascular Neurology Research Foundation, Ireland

Unrestricted Educational Grants: Bayer HealthCare Ireland; Biogen Idec, Ireland; Verum Diagnostica, GmbH

> Copyright © 2019 Stephen J.X. Murphy +353-1-4144217